

**CASE REPORT** 

# Small bowel perforation secondary to intestinal tuberculosis in patient with chronic idiopathic myelofibrosis

Mohamed Shafi, Ikhwan Sani Mohamad, Wan Mokhzani Wan Mokhter, Siti Rahmah Hashim Merican, Zaidi Zakaria, Nik Fatin Amirah Nik Min, Faezahtul Arbaeyah Hussain

Idiopathic myelofibrosis is a myeloproliferative disorder in which blood cell development is abnormal. It causes scarring and fibrotic changes in the bone marrow. Also known as primary myelofibrosis (PMF), this condition is usually chronic and progressive. The exact causative factor is not clear but scientists found that the condition is typically characterized by the mutations in Janus Kinase 2(JAK2) gene. Clinical features of PMF include progressive anemia, symptomatic splenomegaly, and other constitutional symptoms. PMF is associated with a poor prognosis and a marked reduction in life expectancy, with median survival ranging from 3.5 to 6 years. There have been reports on the coexistence of PMF with other granulomatous diseases such as tuberculosis. It was reported that the incidence of tuberculosis is much higher in patients having PMF compared to the normal population. PMF is commonly treated with JAK2 inhibitor (Ruxolitinib) and prednisolone. Several case reports have shown that PMF treatment may lead to opportunistic infections, such as tuberculosis. We would like to report a case of small bowel tuberculosis flare-up by patients of chronic idiopathic myelofibrosis that leads to bowel perforations.

# Mohamed Shafi\* MD

Department of Surgery, School of Medical Sciences, Universiti Sains Malaysia, Kubang Kerian, Kelantan, Hospital Universiti Sains Malaysia, ikhwansani@yahoo.com.my

### Ikhwan Sani Mohamad MD

Department of Surgery, School of Medical Sciences, Universiti Sains Malaysia, Kubang Kerian, Kelantan, Hospital Universiti Sains Malaysia,

Wan Mokhzani Wan Mokhter MD Department of Surgery, School of Medical Sciences, Universiti Sains Malaysia, Kubang Kerian, Kelantan, Hospital Universiti Sains Malaysia,

Siti Rahmah Hashim Merican MD Department of Surgery, School of Medical Sciences, Universiti Sains Malaysia, Kubang Kerian, Kelantan, Hospital Universiti Sains Malaysia,

### Zaidi Zakaria MD

Department of Surgery, School of Medical Sciences, Universiti Sains Malaysia, Kubang Kerian, Kelantan, Hospital Universiti Sains Malaysia,

## Nik Fatin Amirah Nik Min MD

Department of Pathology, School of Medical Sciences, Universiti Sains Malaysia, Kubang Kerian, Kelantan, Malaysia

# Faezahtul Arbaeyah Hussain MD

Department of Pathology,School of Medical Sciences, Universiti Sains Malaysia, Kubang Kerian, Kelantan, Malaysia

\*Corresponding author

The Editorial Board retains the copyright of all material published in the Malta Medical Journal. Any reprint in any form of any part will require permission from the Editorial Board. Material submitted to the Editorial Board will not be returned, unless specifically requested.

### **INTRODUCTION**

myelofibrosis is clonal Idiopathic hematopoietic stem cell disorder due to a mutation in the signaling regulator gene JAK2. condition is widely treated Ruxolitinib which is a JAK2 inhibitor along with prednisolone. The only curative treatment available till now is allogeneic haematopoietic cell transplant.<sup>1</sup> Ruxolitinib prednisolone despite promising has been linked with the risk of opportunistic infections and reactivation of tuberculosis.<sup>2</sup>We herein report a patient with chronic idiopathic myelofibrosis who developed small bowel perforations secondary to the flare-up of gut tuberculosis.

## **CASE REPORT**

A 57-year-old Malay ethnicity male which was diagnosed with primary myelofibrosis since 2014 and under regular haematology follow up referred to the general surgery department for acute onset of generalized abdominal pain. The patient has an underlying history of Pulmonary Tuberculosis (TB) and has completed treatment about ten years ago. He claimed that he was on anti TB drugs for about six months and was tested negative after completion of the therapy. The rest of the family members were screened negative otherwise. The patient gave a history of loss of weight and appetite with persistent lethargy and poor oral intake for the past two months. He has been receiving treatment from the haematology department ever since he was diagnosed with PMF. His JAK2 status was negative while the peripheral blood film showed borderline bicytopaenia with leucoerythroblastic picture and occasional suspicious mononuclear cells. Bone marrow trephine biopsy confirmed the diagnosis of myelofibrosis (in cellular phase). The patient arrived at the emergency department with signs of hypotension and prompt resuscitation measures were taken while arrangement for an urgent chest and abdominal x-rays were ongoing. The initial chest x-ray showed air under the diaphragm and the patient was rushed to the operating room with the diagnosis of perforated gastric ulcer (Figure 1). Upon entering the abdomen noted that there were copious collections with small bowel adhesions especially at the ileum (Figure 2). A segment of the small bowel (ileum) was noted multiple perforations have (three perforations each measuring 2-4mm in diameter) with content leakage. Segmental bowel resection (about 10cm in length), double-barrel stoma with peritoneal lavage was performed. The peritoneal collections were sampled for culture and sensitivity and acid-fast staining. Resected bowel segment HPE came out as perforated granulomatous ileitis secondary to mycobacterium infection (figure 3 and 4). Peritoneal fluid acid-fast staining showed negative for Mycobacterium while the culture and sensitivity showed mixed growth. The patient was subsequently started on anti-TB medications and was put under direct supervision therapy. With our latest follow up, the patient was doing well with no further complications since the operation.

**Figure 1** CXR showed presence of pneumoperitoneum

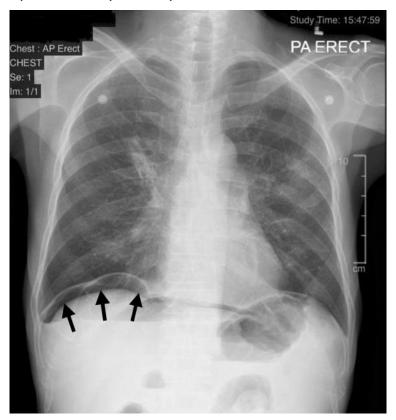

**Figure 2** Laparatomy findings of small bowel adhesions

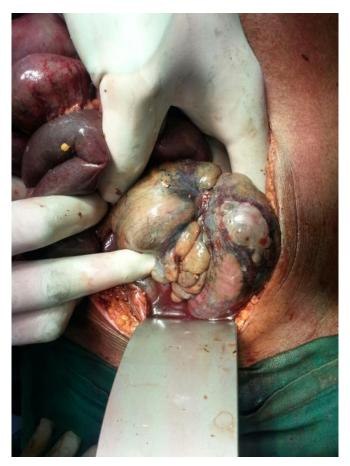

**Figure 3** (Hematoxylin and eosin, 40x magnification) showing granuloma formation composed of epithelioid cells (arrowhead) with oval to elongated nuclei and abundant eosinophilic cytoplasm, surrounded by mature lymphocytes and histiocytes collection. Langerhans cells are also seen (circle) and central caseous necrosis (arrow).

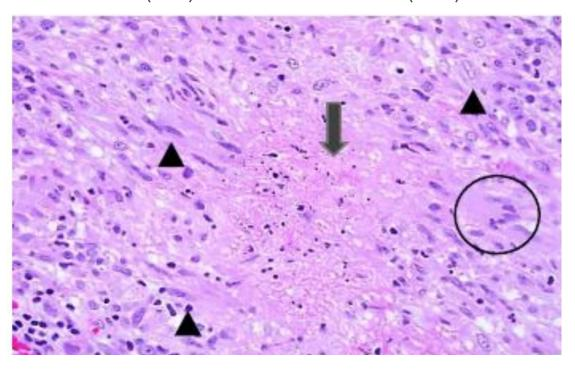

**Figure 4** (Ziehl- Neelsen staining 100x magnification) Numerous scattered magenta coloured, beaded acid fast bacilli (AFB, arrowhead) is seen in between the cells

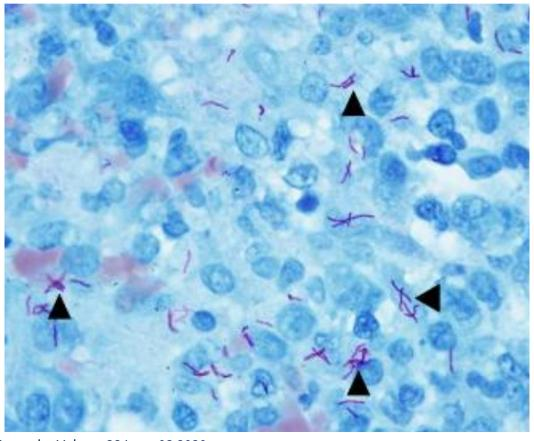

### **DISCUSSION**

Primary Myelofibrosis is a myeloproliferative disorder monoclonal characterized extensive bone marrow fibrosis. Till the present day, treatment for PMF is using Ruxolitinib, a JAK 2 inhibitor along with other newer drugs.<sup>3-4</sup> Curative treatment is by using allogeneic haematopoietic stem transplant with a five-year survival rate.<sup>5</sup> Nonetheless, treatment for PMF has been linked with the risk of weakening host immunity and opportunistic infections.6 Tuberculosis is a granulomatous infection with the hallmark of caseating necrosis that can be found in both pulmonary and extra pulmonary regions. The case that we encountered showed that patients with PMF on treatment have a high probability to get a flare-up of tuberculosis be it pulmonary or extra pulmonary. Despite being JAK2 negative, the patient has been prescribed with long term steroids since 2014 by the haematology unit. He was offered with allogenic stem cell bone marrow transplant which the patient refused. Asymptomatic patients usually do not need treatment. Treatment is subjected to patients to improve their quality of life and to manage the ongoing complications. We would like to establish a link between PMF and TB and the potential flare-up of tuberculosis that might

occur in such patients.7 Interestingly extra pulmonary tuberculosis flare-up in PMF has never been reported before. The coexistence of PMF and TB has been documented decades ago.8 Besides myeloproliferative disease itself, the treatment may potentiate granulomatous infection in the host. As per this case, the patient has a history of pulmonary TB some ten years ago. It is well known that mycobacterium may remain dormant for many years in the host before reactivation.9 We would also like to highlight the importance of strengthening the host immunity once been diagnosed with myeloproliferative disease. As per today, the only curative treatment available is allogeneic stem cell bone marrow transplant. 10 The patient in this case succumbed to the complications of extra pulmonary tuberculosis flare up secondary to the myeloproliferative disease and its treatment. It is a challenge to the treating physician as well as to the patient diagnosed with myeloproliferative disease to endure the uncertainty of the course of the disease. With the reported case above, we should be vigilant in dealing with patients with myeloproliferative disease the complications of the current treatment modalities and definitely to be aware of tuberculosis flare up both pulmonary and extra-pulmonary.

# **REFERENCES**

- Al-Shaibani, Z., AL-Shaibani, E., Remberger, M., Lam, W., Law, A., Michelis, F. V., Kumar, R. Risk Factors for Primary and Secondary Graft Failure in Allogenic Hematopoietic Cell Transplantation: A Single Center Study. Blood.2019 Nov;134(1):2046. doi.org/10.1182/blood-2019-124208
- 2. Panda, A., Chandrashekhara, S. H., Nambirajan, A., & Mishra, P. Idiopathic myelofibrosis with disseminated hepatosplenic, mesenteric, renal and pulmonary extramedullary haematopoeisis, portal hypertension and tuberculosis: Initial presentation and 2 years follow-up. BMJ Case Reports. 2016 Dec; 136(1): 1-5. doi: 10.1136/bcr-2016-217854

- Verstovsek, S., Mesa, R. A., Gotlib, J., Levy, R. S., Gupta, V., DiPersio, J. F., Kantarjian, H. M. A doubleblind, placebo-controlled trial of ruxolitinib for myelofibrosis. New England Journal of Medicine. 2012;366(1):799-807. doi: 10.1056/NEJMoa1110557
- Mesa, R. A., Gotlib, J., Gupta, V., Catalano, J. V., Deininger, M. W., Shields, A. L., Verstovsek, S. Effect of ruxolitinib therapy on myelofibrosis-related symptoms and other patient-reported outcomes in COMFORT-I: A randomized, double-blind, placebocontrolled trial. Journal of Clinical Oncology.2013;31(10):1285-1292. doi: 10.1200/JCO.2012.44.4489.
- Reilly, J. T., Mcmullin, M. F., Beer, P. A., Butt, N., Conneally, E., Duncombe, A., Harrison, C. N. Guideline for the diagnosis and management of myelofibrosis. British Journal of Haematology. 2012;158(4):453-471. doi.org/10.1111/j.1365-2141.2012.09179.
- Jin, Y., Shi, Q., Peng, C., Yu, H., Zhang, X., & Ye, X. Myelofibrosis with Tuberculosis: A Case Report. American Journal of Medical Case Reports.2016;4(7):240-241. doi:10.12691/ajmcr-4-7-6

- Tsukamoto, Y., Kiyasu, J., Tsuda, M., Ikeda, M., Shiratsuchi, M., Ogawa, Y., & Yufu, Y. Fatal disseminated tuberculosis during treatment with ruxolitinib plus prednisolone in a patient with primary myelofibrosis: A case report and review of the literature. Internal Medicine. 2018;57(9):1297-1300. doi: 10.2169/internalmedicine.9165-17
- Dyke, S. C. Some Cases of Aleukemia or Aplastic Anaemia Associated with Thrombopenia. The Lancet. 1924;1(1):1048-51
- Lillebaek, T., Dirksen, A., Baess, I., Strunge, B., Thomsen, V., & Andersen, Å. B.Molecular evidence of endogenous reactivation of Mycobacterium tuberculosis after 33 years of latent infection. Journal of Infectious Diseases.2002;185(3):401-404. doi.org/10.1086/338342
- Jain, T., Mesa, R. A., & Palmer, J. M. Allogeneic Stem Cell Transplantation in Myelofibrosis. Biology of Blood and Marrow Transplantation.2017;23(9):1429-1436. doi: 10.1016/j.bbmt.2017.05.007